


LETTER TO THE EDITOR

Open Access



# Regional computed tomography perfusion deficits in patients with hypoglycemia: two case reports

Jennifer Sartor-Pfeiffer<sup>1,2\*</sup> , Mirjam Lingel<sup>1,2</sup>, Maria-Ioanna Stefanou<sup>1,2</sup>, Tobias Lindig<sup>3</sup>, Benjamin Bender<sup>3</sup>, Sven Poli<sup>1,2</sup>, Ulf Ziemann<sup>1,2</sup>, Andreas Fritsche<sup>4,5</sup>, Katharina Feil<sup>1,2</sup> and Annerose Mengel<sup>1,2</sup>

## Abstract

**Background:** Hypoglycemia in patients with diabetes mellitus, particularly type 1 can mimic acute ischemic stroke by causing focal neurological deficits. In acute ischemic stroke, the interpretation of emergency imaging including computed tomography with angiography and perfusion is crucial to guide revascularizing therapy including intravenous thrombolysis. However, different metabolic abnormalities and stroke mimics can cause focal hypoperfusion.

**Methods:** We describe two type 1 diabetes patients presenting with acute focal neurological deficits and hypoglycemia, who underwent multimodal computed tomography and follow-up imaging.

**Case presentation:** Patient 1, a 20-year-old man presented with aphasia and interstitial glucose level of 54 mg/dl. Patient 2, a 77-year-old man presented with aphasia, mild right-sided brachiofacial paresis and interstitial glucose level of 83 mg/dl. On brain imaging, no acute infarct signs were noted. Yet, both had focal left hemispheric cerebral hypoperfusion without large-vessel occlusion or stenosis. Due to persistent symptoms after normalization of blood glucose and despite a perfusion imaging pattern that was interpreted as non-typical for ischemia, both patients underwent thrombolysis without any complications.

**Conclusion:** Computed tomography perfusion might help to discriminate hypoglycemia with focal neurological signs from acute stroke, but further evidence is needed.

**Keywords:** Hypoglycemia, Ischemic stroke, Stroke mimic, Hypoperfusion, Computed tomography perfusion, Type 1 diabetes mellitus, Case report

Hypoglycemia is feared in type 1 diabetes mellitus (T1DM) and can manifest with focal neurological signs (HFNS) [1] as stroke mimic (SM). In acute ischemic stroke (AIS), interpretation of emergency multimodal computed tomography (CT) is crucial to provide intravenous thrombolysis (IVT). Especially CT perfusion (CTP) could help to differentiate AIS from HFNS [2].

Focal transient lesions in cerebral diffusion weighted (DWI) magnetic resonance imaging (MRI) have been described in HFNS [1]. Focal hypoperfusion in CTP in conjunction with HFNS has been previously reported once [3].

We describe two patients with T1DM and initial hypoglycemia receiving IVT due to persistent neurological deficits despite normalization of blood glucose levels (BGL). Multimodal CT on admission and follow-up non-contrast CT (ncCT) were performed in both, and 1.5 Tesla MRI in patient 1. CTP was performed as part of standard clinical practice protocol. In CTP, salvageable

\*Correspondence: [jennifer.sartor-pfeiffer@med.uni-tuebingen.de](mailto:jennifer.sartor-pfeiffer@med.uni-tuebingen.de)

<sup>1</sup> Department of Neurology and Stroke, Eberhard-Karls University of Tübingen, Tübingen, Germany  
Full list of author information is available at the end of the article



tissue was calculated based on mismatch ratio as follows: hypoperfusion area with  $T_{max} > 6$  s (tissue at risk) minus ischemic core with cerebral blood flow (CBF)  $< 30\%$  [4]. Volume of hypoperfusion was measured manually based on CBF for both patients and time-to-peak (TTP) in patient 2 (or time-to-drain as most relevant in patient 1) and calculated with ABC/2-formula [5].

### Case 1

A 20-year-old man with T1DM woke up with headache and dizziness, measured interstitial glucose level (IGL) of 54 mg/dl, and took glucose orally. Two hours later he woke up with aphasia. With BGL of 81 mg/dl, emergency medical physicians administered intravenous glucose. Examination on admission (BGL of 129 mg/dl) revealed moderate fluent aphasia. CTP showed focal hypoperfusion left parieto-temporally ( $T_{max}$  2.6 s on TTP) (Fig. 1)



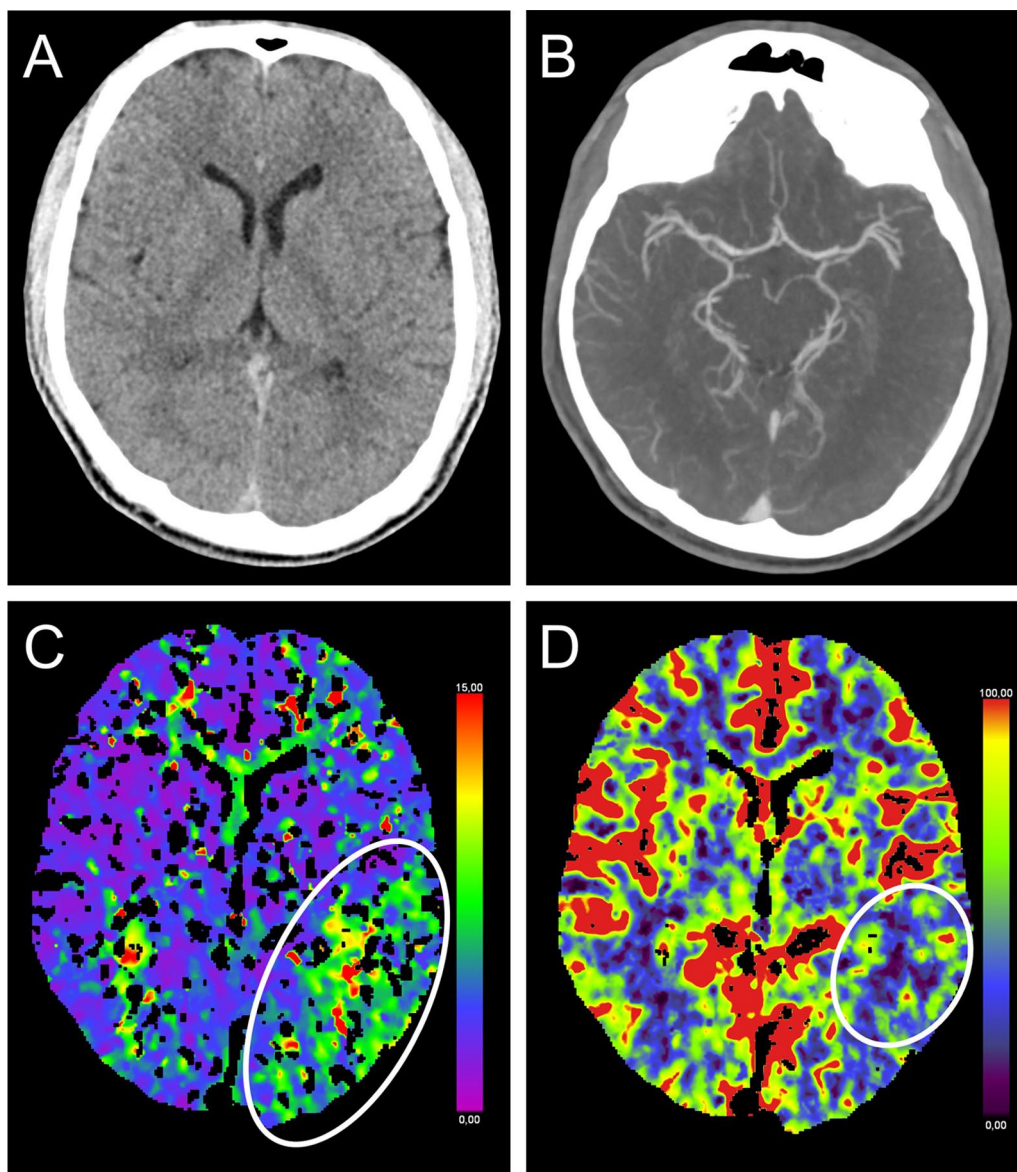

**Fig. 1** NcCT, CTA, and CTP of patient 1. Exemplary cuts of first ncCT (A), CTA (B), and CTP (C–D) 87 min after onset of aphasia. CTA without relevant stenosis of extra- or intracranial vessels (B). Follow-up ncCT 31 h after onset (not shown) did not show infarct demarcation compared to first ncCT (A). Hypoperfusion parieto-temporal on TTD (C) and smaller reduced perfusion on CBF (D) marked with circle. Only mild delay (2 s) was detected in corresponding TTP. CBF, cerebral blood flow; CT, computed tomography; CTA, CT angiography; CTP, CT perfusion; ncCT, non-contrast CT; TTD, time-to-drain; and TTP, time-to-peak

[4, 5] without large-vessel occlusion or stenosis in CT angiography (CTA). Due to persisting symptoms >60 min after normalized BGL, patient received IVT 110 min after onset. The next day, he was asymptomatic. MRI after 53 h revealed punctual and transient cortical DWI lesion without apparent diffusion coefficient (ADC) reduction left parietally.

### Case 2

A 77-year-old man with T1DM was found with acute aphasia. Attributing his symptoms to hypoglycemia, he took glucose orally (IGL of 83 mg/dl). Several comorbidities, including coronary heart disease, ischemic cardiomyopathy, and implanted non-MRI-conditional pacemaker were known. Upon admission, examination revealed non-fluent aphasia and mild right-sided

brachiofacial paresis. Admission BGL was 83 mg/dl 50 min after onset. NcCT showed chronic right cerebellar ischemic defect. CTP showed hypoperfusion left frontal and parieto-temporo-occipitally (Tmax 2.6 s on TTP) [4, 5] without large-vessel occlusion or stenosis in CTA (Fig. 2). With persisting symptoms >30 min after normalized BGL and hypoperfusion on TTP, patient 2 received IVT 82 min after onset. Forty-three hours later, he was asymptomatic. NcCT after 24 h excluded demarcation.

### Discussion

SM pose diagnostic challenges and especially HFNS requires neurologic co-assessment. MRI is first choice modality in differentiating SM from AIS, but often not available 24/7. CT is often used as primary diagnostic modality and CTP is known for high diagnostic accuracy



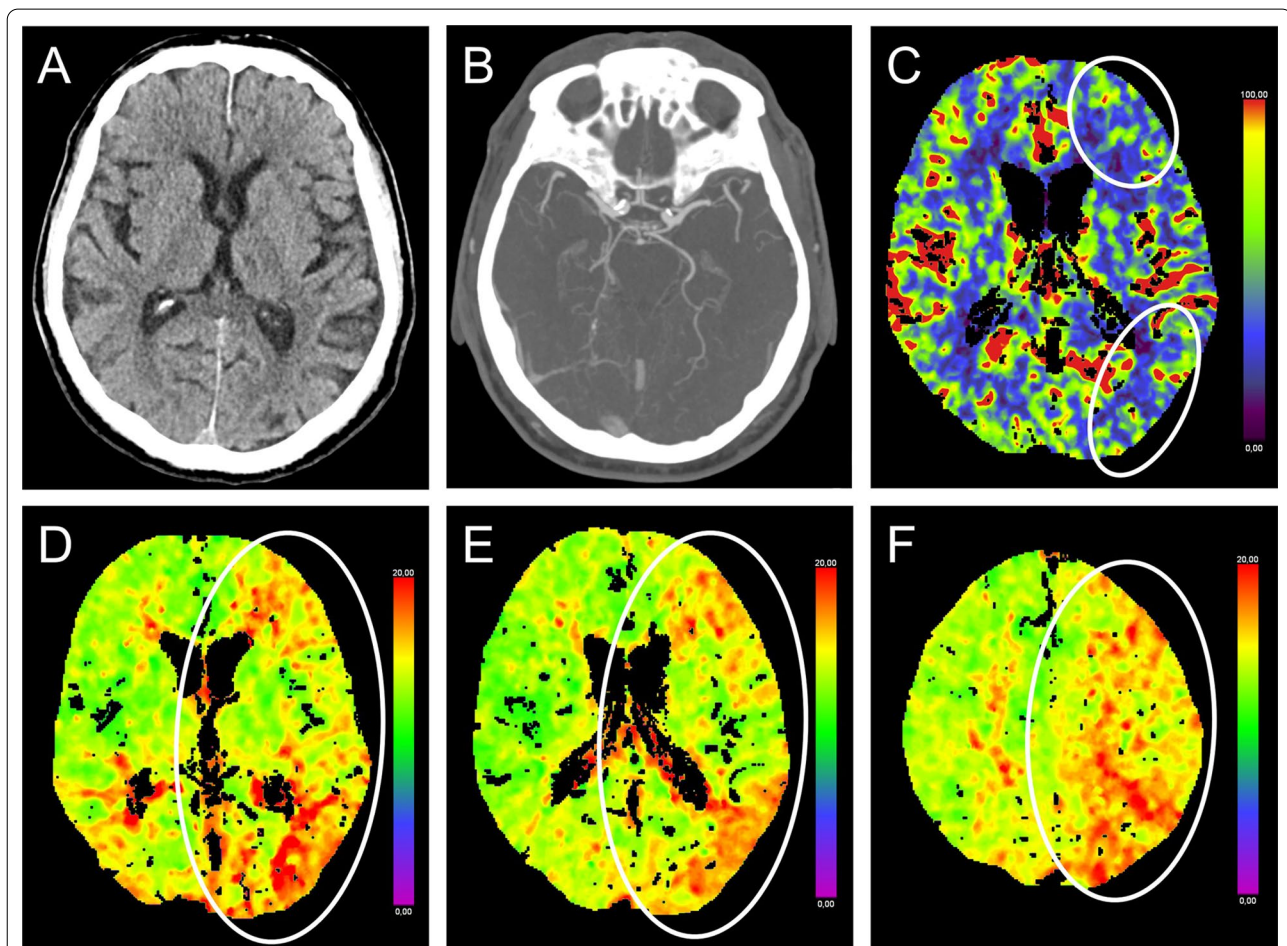

**Fig. 2** NcCT, CTA, and CTP of patient 2. Exemplary cuts of first ncCT (A), CTA (B), and CTP (C–F) 70 min after onset of symptoms. CTA without relevant stenosis but with elongation of extra- or intracranial vessels (B). Follow-up ncCT 24 h after onset (not shown) did not show infarct demarcation compared to first ncCT (A). Hypoperfusion in left frontal and left parieto-temporo-occipital areas on TTP with Tmax of >6 s (D–F) and smaller reduced perfusion on CBF (C) marked with circle. CBF, cerebral blood flow; CT, computed tomography; CTA, CT Angiography; CTP, CT Perfusion; ncCT, non-contrast CT; Tmax, time-to-maximum; and TTP, time-to-peak

in predicting mismatch between infarct core and salvageable tissue in AIS [6]. CTP can facilitate the early differentiation of AIS from SM [2, 7, 8], including migraine [7] or seizures [8]. In diabetic patients, focal lesions on DWI MRI following HFNS have been previously detected [1].

Neuroglycopenic symptoms usually manifest below a threshold of 70 mg/dl, which shifts to higher threshold in poorly controlled T1DM [9], also found in our patients based on HbA1c-findings (HbA1c 9.1% in patient 1, 9.6% in patient 2), possibly resulting in neuroglycopenic symptoms *above* 70 mg/dl.

In patient 1, we found a transient punctual DWI lesion without ischemia-typical ADC decrease, which topologically did not explain aphasia. Together with patient's young age, AIS must be questioned discussing symptoms as HFNS/SM. In patient 2, symptoms persisted >24 h, but without demarcation in ncCT. Considering patient's high vascular risk profile and chronic cerebellar infarct, AIS seems possible. We excluded status epilepticus as differential diagnosis in both cases due to EEG with focal left hemispheric slowing but without epileptic potentials [10], while the patients were still symptomatic.

Concerning diagnosis, time course of neurological manifestations with acute symptom onset, persisting deficits despite normalized BGL, and slow symptom recovery following IVT, support cerebrovascular origin. Yet, hypoperfusion could not be fully aligned with vascular territories and was finally considered as non-typical for AIS [4]. Thus, we cannot clearly differentiate between hypoperfusion due to hypoglycemia or AIS in our cases. Other important differential diagnoses should also be considered, including migraine [7] or status epilepticus [8, 10], and early EEG should be conducted in every patient.

Clinical awareness of regional hypoperfusion in T1DM patients with hypoglycemia is crucial. If neurologic deficits persist despite restoration of normoglycemia, emergency physicians should consider AIS and not postpone recanalization therapy if necessary. Further studies to clarify if CTP can help distinguishing HFNS from AIS are necessary.

#### Abbreviations

ADC: Apparent diffusion coefficient; AIS: Acute ischemic stroke; BGL: Blood glucose level; CBF: Cerebral blood flow; CT: Computed tomography; CTA: Computed tomography angiography; CTP: Computed tomography perfusion; DWI: Diffusion weighted images; HFNS: Hypoglycemia with focal neurological signs; IGL: Interstitial glucose level; IVT: Intravenous thrombolysis; MRI: Magnetic resonance imaging; T1DM: Type 1 diabetes mellitus; ncCT: Non-contrast CT; SM: Stroke mimic; Tmax: Time-to-maximum; TTP: Time-to-peak.

#### Acknowledgements

We thank the participating patients for their consent for publication. Parts of this case report were presented on European Stroke Organization Conference 2021 (September 1–3, 2021) as an e-poster.

#### Author contributions

JSP drafted the first version of this manuscript. AM conceptualized the manuscript. JSP, ML, MS, and AM were responsible for data analysis. JSP, KF, AM, UZ, and SP were responsible for the neurological management of the patients. KF, UZ, SP, and AM supervised neurological content of the manuscript. BB and TL were responsible for the analysis and provision of imaging data and supervised neuroradiological content. AF was responsible for diabetologic therapy of patients and supervised diabetologic content. All authors revised and adapted the manuscript. All authors read and approved the final manuscript.

#### Funding

We have not received funding for this specified work.

#### Availability of data and materials

The datasets used and/or analyzed during the current study are available from the corresponding author on reasonable request.

#### Declarations

##### Ethics approval and consent to participate

Both patients gave their written informed consent for participation. The approval by the ethics committee of the medical faculty of Eberhard-Karls University of Tübingen was not required.

##### Consent for publication

Both patients gave their written informed consent for publication.

##### Competing interests

KF received funding for Lexi study from Boehringer-Ingelheim outside of the presented work. UZ has received grants from European Research Council, German Research Foundation, German Ministry of Education and Research, Biogen Idec GmbH, Servier, and Janssen Pharmaceuticals NV, all not related to this work; and consulting honoraria from Biogen Idec GmbH, Bayer Vital GmbH, Bristol-Myers Squibb GmbH, Pfizer, CorTec GmbH, Medtronic GmbH, all not related to this work. SP received speaker's honoraria and consulting honoraria from Bayer, Boehringer-Ingelheim, Bristol-Myers Squibb/ Pfizer, Daiichi Sankyo, and Werfen, reimbursement for congress traveling and accommodation from Bayer and Boehringer-Ingelheim, and research support from Bristol-Myers Squibb/Pfizer (significant), Boehringer-Ingelheim, Daiichi Sankyo (significant), and Helena Laboratories (all other contributions: modest). All competing interest are outside the present work. BB is co-founder and share-holder of AIRamed and has received consultancy fees from Medtronic, all outside of the submitted work. TL is co-founder, CEO and share-holder of AIRamed, he has received grants from the Alzheimer Forschung Initiative e.V., travel grants from Bayer and presentation fees from Roche, all outside of the submitted work. AM, AF, MS, ML and JSP have no competing interests to declare.

#### Author details

<sup>1</sup>Department of Neurology and Stroke, Eberhard-Karls University of Tübingen, Tübingen, Germany. <sup>2</sup>Hertie-Institute for Clinical Brain Research, Eberhard-Karls University of Tübingen, Hoppe-Seyley Str.3, 72076 Tübingen, Germany. <sup>3</sup>Department of Diagnostic and Interventional Neuroradiology, Eberhard-Karls University of Tübingen, Tübingen, Germany. <sup>4</sup>Department of Internal Medicine IV, Division of Diabetology, Endocrinology and Nephrology, Eberhard-Karls University Tübingen, Tübingen, Germany. <sup>5</sup>Institute for Diabetes Research and Metabolic Diseases of the Helmholtz Center Munich at the University of Tübingen, Tübingen, Germany.

Received: 29 April 2022 Accepted: 17 June 2022

Published online: 22 August 2022

#### References

- Ohshita, T., et al. (2015). Hypoglycemia with focal neurological signs as stroke mimic: Clinical and neuroradiological characteristics. *Journal of the Neurological Sciences*, 353(1–2), 98–101.

2. Hopyan, J., et al. (2010). Certainty of stroke diagnosis: Incremental benefit with CT perfusion over noncontrast CT and CT angiography. *Radiology*, 255(1), 142–153.
3. Singh, R.-J., Doshi, D., & Barber, P. A. (2021). Hypoglycemia causing focal cerebral hypoperfusion and acute stroke symptoms. *Canadian Journal of Neurological Sciences / Journal Canadien des Sciences Neurologiques*, 48(4), 550–552.
4. Campbell, B. C., et al. (2012). Comparison of computed tomography perfusion and magnetic resonance imaging perfusion-diffusion mismatch in ischemic stroke. *Stroke*, 43(10), 2648–2653.
5. Sims, J. R., et al. (2009). ABC/2 for rapid clinical estimate of infarct, perfusion, and mismatch volumes. *Neurology*, 72(24), 2104–2110.
6. Dehkharghani, S., et al. (2015). Performance and predictive value of a user-independent platform for CT perfusion analysis: Threshold-derived automated systems outperform examiner-driven approaches in outcome prediction of acute ischemic stroke. *AJNR. American Journal of Neuroradiology*, 36(8), 1419–1425.
7. Ridolfi, M., et al. (2018). Migrainous aura as stroke-mimic: The role of perfusion-computed tomography. *Clinical Neurology and Neurosurgery*, 166, 131–135.
8. Lucas, L., et al. (2021). Acute ischemic stroke or epileptic seizure? Yield of CT perfusion in a “code stroke” situation. *American Journal of Neuroradiology*, 42(1), 49–56.
9. Cryer, P. E., Davis, S. N., & Shamoon, H. (2003). Hypoglycemia in diabetes. *Diabetes Care*, 26, 1902–1912.
10. Trinka, E., et al. (2015). A definition and classification of status epilepticus—Report of the ILAE Task Force on classification of status epilepticus. *Epilepsia*, 56(10), 1515–1523.

### Publisher's Note

Springer Nature remains neutral with regard to jurisdictional claims in published maps and institutional affiliations.

Ready to submit your research? Choose BMC and benefit from:

- fast, convenient online submission
- thorough peer review by experienced researchers in your field
- rapid publication on acceptance
- support for research data, including large and complex data types
- gold Open Access which fosters wider collaboration and increased citations
- maximum visibility for your research: over 100M website views per year

At BMC, research is always in progress.

Learn more [biomedcentral.com/submissions](https://biomedcentral.com/submissions)

